

Journal of Advances in Medicine and Medical Research

**32(13): 1-6, 2020; Article no.JAMMR.59382 ISSN: 2456-8899** (Past name: British Journal of Medicine and Medical Research, Past ISSN: 2231-0614, NLM ID: 101570965)

# A Case of Tacotsubo Cardiomyopathy - How We Uncovered the Diagnosis

V. Andova<sup>1</sup>, M. Otljanska<sup>1\*</sup>, H. Taravari<sup>1</sup>, A. Jovkovski<sup>1</sup>, N. Kostova<sup>1</sup>, E. Caparoska<sup>1</sup> and B. Zafirovska<sup>1</sup>

<sup>1</sup>University Clinic of Cardiology-Skopje, North Macedonia.

## Authors' contributions

This work was carried out in collaboration among all authors. All authors read and approved the final manuscript.

#### Article Information

DOI: 10.9734/JAMMR/2020/v32i1330547 <u>Editor(s):</u> (1) Dr. Murali P. Vettath, India. <u>Reviewers:</u> (1) Jomin Jose, Sumandeep Vidyapeeth, India. (2) Bahaaedin Abdelwahid Elkhader, Taif University, Saudi Arabia. Complete Peer review History: <u>http://www.sdiarticle4.com/review-history/59382</u>

Case Report

Received 22 May 2020 Accepted 28 July 2020 Published 08 August 2020

## ABSTRACT

**Introduction:** Tacotsubo cardiomyopathu (TTC) is a stress-induced condition characterized by transient appical hypokinesia and is usually caused by stress-induced catecholamine release with toxic action that leads to stunning myocardium.

**Methods and Results:** The patient was a 62 year old woman without any history of heart disease and she admitted with chest pain and electrocardiography (ECG) with ST segment elevation in the precordial leads and troponins suggesting acute anterior myocardial infarction (MI). Emergency coronary angiography which is performed showed no significant coronary artery disease. Echocardiography showed reduced LV ejection fraction with left ventricular apical ballooning and (LV) thrombus. Cardiac magnetic resonance imaging showed localized hypokinesia of the mid septal segments and akinesis of all segments of the apex of the left ventricle and T2 hyperintesity consistent with myocardial transmural oedema in the same area with diffuse involvement. During the hospitalizasion patient was treated with single antiplatelet, anticoagulation therapy, diuretics, angiotensin-converting-enzyme inhibitors (ACE inhibitors) and beta blockers for treatment of heart failure reduced Ejection fraction (HFrEF). At 3 months follow up ECG was normal with reversal of symptoms and regression of wall motion abnormalities at echocardiography. According to investigation results, a diagnosis of takotsubo syndrome (TTS) was established. **Conclusion:** Tako-tsubo cardiomyopathy often presents as an acute coronary syndrome with ST segment changes, as ST-segment elevation and/or T-wave inversion. Clinical presentation is characterized by acute coronary artery disease, in the absence of obstruction, verified by coronarography.Diagnostic methods are very important to make true decision of Tacotsubo cardiomyopathy.

Keywords: Acute coronary syndrome; left ventricle dysfunction; tacotsubo cardiomyopathy.

## **1. INTRODUCTION**

Takotsubo cardiomyopathy, also known as stress cardiomyopathy and it is a sudden, transient cardiac syndrome that involves dramatic left ventricular apical akinesis and mimics acute coronary syndrome (ACS). It was first described in Japan in 1990 by Sato et al. [1]. Patients often present with chest pain, have ST-segment elevation on ECG, and have elevated cardiac enzyme levels consistent with MI. More than 90% of reported cases are women ages 58-70 and up to 5% of women suspected of having a heart attack having this disorder. However, when the patient undergoes cardiac angiography, LV apical ballooning is present, and there is no significant coronary artery stenosis [2-3].

Some authors have proposed a hypothesis that in some individuals, neurohormonal stimulation results in acute myocardial dysfunction, as reflected by the characteristic LV wall-motion abnormality of takotsubo cardiomyopathy. Whether this is triggered by multivessel spasm, thrombosis, epicardial vessel occlusion, or direct myocardial toxicity remains to be seen [4].

The exact etiology of takotsubo (stress) cardiomyopathy (broken heart syndrome) is still unknown, but several theories have been proposed and are under investigation and these include the following: multivessel coronary artery spasm, impaired cardiac microvascular function, impaired myocardial fatty acid metabolism, acute coronary syndrome (ACS) with reperfusion injury, endogenous catecholamine-induced myocardial stunning and microinfarction, underlying coronary endothelial dysfunction [5-8].

The modified Mayo Clinic criteria for diagnosis of takotsubo cardiomyopathy [9] can be applied to a patient at the time of presentation.

Presence of apical LV hypokinesis or akinesis, absence of obstructive coronary disease or angiographic evidence of acute plaque rupture, New ECG abnormalities (either ST-segment elevation and/or T-wave inversion) or modest elevation in the cardiac troponin level.

Patients with takotsubo (stress) cardiomyopathy should be treated as having acute coronary syndrome (ACS) until proved otherwise.

The aim of this paper is to present the female patient with tacotsubo cardiomyopathy with clinical presentation, diagnosis, treatment and follow up of this condition.

## 2. CASE PRESENTATION

A 62-year-old female patient was admitted to our institution complaining of chest pain and dyspnea. She described it as tightness in the chest and both of her forearms that irradiated to her back with difficulties in breathing. Chest pain started several hours before admission. Symptoms started after a stressful family event. From past medical history she only has hypertension controlled with ACE inhibitors -Enalapril 20 mg twice daily.

Laboratory analyses revealed high-sensitive troponin elevation. Urgent coronary angiography was performed after her initial evaluation and ruled out any significant coronary artery disease. Echocardiography showed reduced left ventricular ejection fraction with left ventricle apical ballooning, with thrombus in this segments of interventricular septum. Global longitudinal strain showed pathological values on apical region of LV (Fig. 2). Thrombus was present in the apex of the LV 25x17mm.

## 2.1 Diagnosis and Management

Subsequently, according to ESC guidelines for differential diagnosis of myocardial infarction with no obstructive coronary artery (MINOCA) the patient underwent cardiac magnetic resonance imaging, which showed localized hypokinesia of the mid septal segments and akinesis of all segments of the apex of the LV and T2 hyperintesity consistent with myocardial transmural oedema in the same area with diffuse involvement. A thrombus was present in the apex of the LV measuring 8x13 mm (Fig. 3,).

treatment of Heart failure with reduce Ejection fraction (HFrEF).

Patient was treated with single antiplatelet, anticoagulation therapy for the apical thrombus, diuretics, beta blockers and ACE inhibitors for

During hospitalization ECG changes evolved in localized inversion of T waves in anterolateral leads (Fig. 4).

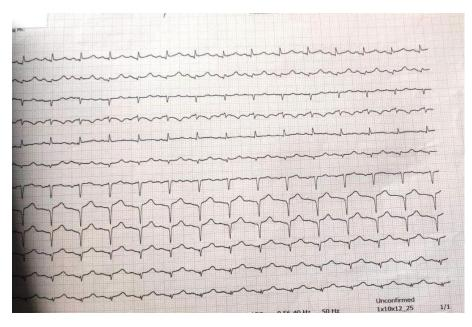

Fig. 1. Initial ECG showed ST segment elevation in the precordial leads V1 to V6, DI and aVL

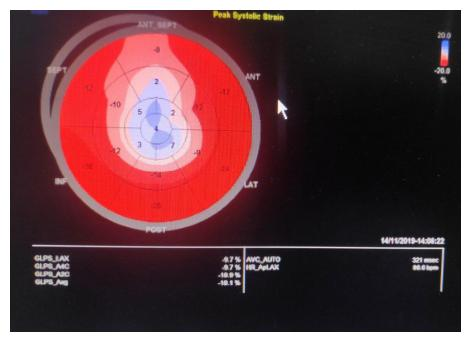

Fig. 2. Global longitudinal strain in Takotsubo cardiomyopat

Otljanska et al.; JAMMR, 32(13): 1-6, 2020; Article no.JAMMR.59382

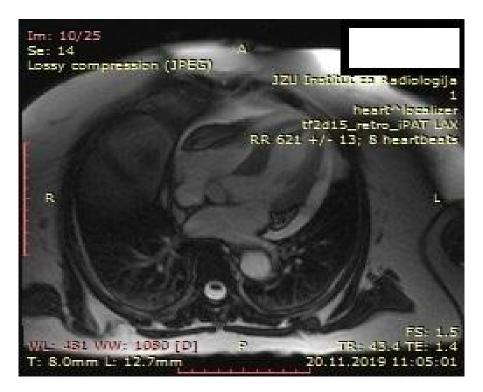

Fig. 3. Magnetic resonance of the heart in Takotsubo cardiomyopathy

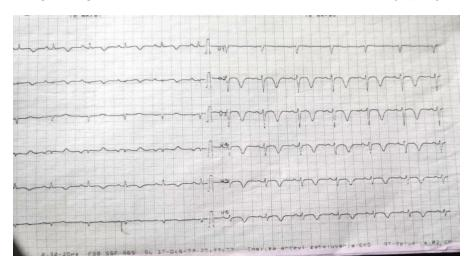

Fig. 4. ECG changes evolved in localized inversion of T waves in anterolateral leads

#### 2.2 Follow Up-outcome

Patient was discharged in a stable condition with the same medications.

After 2 months follow up, control echocardiography showed regression of wall motion abnormalities and no thrombus present. (Fig. 5).

According to all investigation and results, a diagnosis of Takotsubo syndrome (TTS) was established.

#### 3. DISCUSSION

Takotsubo cardiomyopathy or apical ballooning syndrome (ABS) is a syndrome distinct from ACS. This disorder is named by "takotsubo" Otljanska et al.; JAMMR, 32(13): 1-6, 2020; Article no.JAMMR.59382



Fig. 5. Global longitudinal strain after 2 months

cardiomyopathy because during the acute phase of the syndrome, the left ventricle bulges and takes on a balloon shape. This syndrome is a relatively newly defined disease first described in Japan in 1990<sup>1</sup> and ballon shape is similar in appearance to the Japanese fisherman's takotsubo, meaning an octopus trap. In this report, we presented an case of female patient of takotsubo cardiomyopathy, detailing all diagnostic modalities available for correct diagnosis in this condition.

Numerous studies have been published about cases with apical ballooning and transient left ventricular dysfunction after enduring severe emotional or physical stress. [10-15].

From one of the largest series of patients with TTS published in the New England Journal of Medicine it's clear that this syndrome is much more common than previously imagined.<sup>15</sup> According to this study in all of the cases with TTS there is a trigger that is usually an event of physical or emotional stress that led to the acute presentation.

In the majority of cases in TTS there is a nonobstructive CAD with signs of myocardial ischemia as chest pain, ECG changes, elevated cardiac biomarkers, as well as ventricular dysfunction and is usually caused by severe and prolonged microvascular constriction. In our case TTC induced a reversible LV apical akinesia/dyskinesia resulting in myocardial stunning that was diagnosed on advance echocardiography and MRI. Clinical presentation was characterized by evidence of acute coronary artery disease, but in the absence of obstruction, verified by coronarography. Also the data from the patients' history as age and gender, the postmenopausal context, and the transient large apical and mid ventricular segments wall motion dysfunctions, favored the diagnosis of TTC [13].

Reversal of the symptoms and regression of wall motion abnormalities on advance echocardiography at follow up was the key finding in our investigations.

It is important to note that this syndrome is harmless and is associated with increased mortality as a part of MINOCA and can cause increased percentage of arrhythmias, cardiogenic shock and death. Correct diagnosis and evidence based treatment is essential in successful management of these syndrome.

#### 4. CONCLUSIONS

Tako-tsubo cardiomyopathy often presents as an acute coronary syndrome with ST segment changes, as ST-segment elevation and/or Twave inversion.Clinical presentation is characterized by acute coronary artery disease, in the absence of obstruction, verified by coronarography. Reversal of symptoms and regression of wall motion abnormalities at echocardiography at follow up is the key finding of this condition. Medications used to treat takotsubo cardiomyopathy in this case include antiplatelet, anticoagulation therapy for the apical thrombus, diuretics, beta blockers and ACE inhibitors for treatment of HFrEF. Additionally, we Tako-tsubo must acknowledge that cardiomyopathy represents etiologic differential diagnosis of MINOCA. Diagnostic methods are very important to make true decision of Tacotsubo cardiomyopathy and MINOCA.

## CONSENT

We have informed consent obtained from patient.

#### ETHICAL APPROVAL

It is not applicable.

#### **COMPETING INTERESTS**

Authors have declared that no competing interests exist.

## REFERENCES

- Sato H, Tateishi H, Uchida T, et al. Kodama K, Haze K, Hon M, Eds. Clinical aspect of myocardial injury: From Ischaemia to Heart Failure. Tokyo: Kagakuhyouronsya. 1990;56-64.
- Dawson DK. Acute stress-induced (takotsubo) cardiomyopathy. Heart. 2018; 104(2):96-102.
- Kurisu S, Kihara Y. Clinical management of takotsubo cardiomyopathy. Circ J. 2014; 78(7):1559-66.
- Lindsay J, Paixao A, Chao T, Pichard AD. Pathogenesis of the Takotsubo syndrome: a unifying hypothesis. Am J Cardiol. 2010; 106(9):1360-3.
- 5. Afonso L, Bachour K, Awad K, Sandidge G. Takotsubo cardiomyopathy: pathogenetic insights and myocardial

perfusion kinetics using myocardial contrast echocardiography. Eur J Echocardiogr. 2008;9(6):849-54.

- Angelini P, Uribe C. Is transient takotsubo syndrome associated with cancer? Why, and with what implications for oncocardiology? [editorial]. J Am Heart Assoc. 2019;8(15):e013201.
- Lindsay J, Paixao A, Chao T, Pichard AD. Pathogenesis of the Takotsubo syndrome: a unifying hypothesis. Am J Cardiol. 2010; 106(9):1360-3.
- Khallafi H, Chacko V, Varveralis N, Elmi F. Broken heart syndrome: Catecholamine surge or aborted myocardial infarction?. J Invasive Cardiol. 2008;20(1):E9-13.
- 9. Kawai S, Kitabatake A, Tomoike H. Guidelines for diagnosis of takotsubo (ampulla) cardiomyopathy. Circ J. 2007; 71(6):990-2.
- Pavin D, Le Breton H, Daubert C. Human stress cardiomyopathy mimicking acute myocardial syndrome. Heart. 1997;78(5): 509–511.
- Kawai S, Suzuki H, Yamaguchi H, et al. Ampulla cardiomyopathy ('takotsubo' cardiomyopathy) -- reversible left ventricular dysfunction: with ST segment elevation. Japanese Circulation Journal. 2000;64(2):156-9.
- 12. Brandspiegel HZ, Marinchak RA, Rials SJ, Kowey P. A broken heart. Circulation. 1998;98(13):1349.
- Tsuchihashi K, Ueshima K, Uchida T, et al. Transient left ventricular apical ballooning without coronary artery stenosis: a novel heart syndrome mimicking acute myocardial infarction. Journal of the American College of Cardiology. 2001; 38(1):11-18.
- 14. Ghadri JR, Ruschitzka F, Lüscher TF, Templin C. Takotsubo cardiomyopathy: Still much more to learn. Heart. 2014;100: 1804–1812.
- Templin C, Ghadri JR, Diekmann J, et al. Clinical features and outcomes of takotsubo (stress) cardiomyopathy. N Engl J Med. 2015;373:929–938.

© 2020 Otljanska et al.; This is an Open Access article distributed under the terms of the Creative Commons Attribution License (http://creativecommons.org/licenses/by/4.0), which permits unrestricted use, distribution, and reproduction in any medium, provided the original work is properly cited.

Peer-review history: The peer review history for this paper can be accessed here: http://www.sdiarticle4.com/review-history/59382